

Start



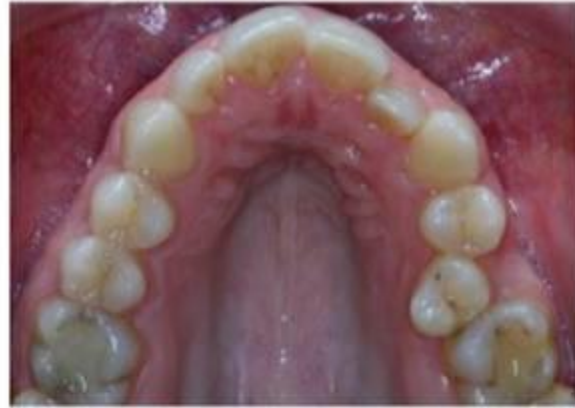

Adult female

Relapse of previous  
orthodontic treatment

Class III skeletal discrepancy

Asymmetry in smile between  
left & right side



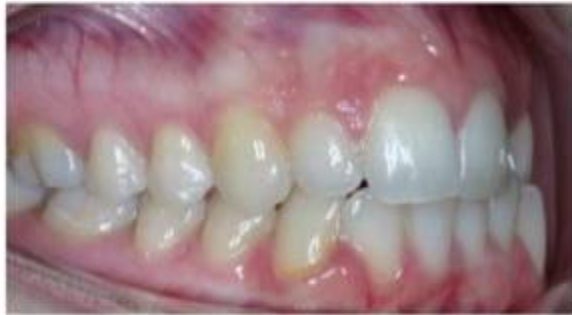

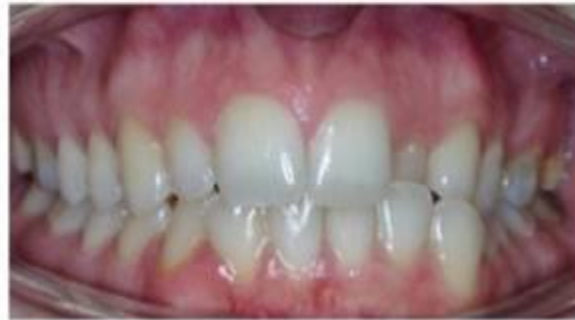

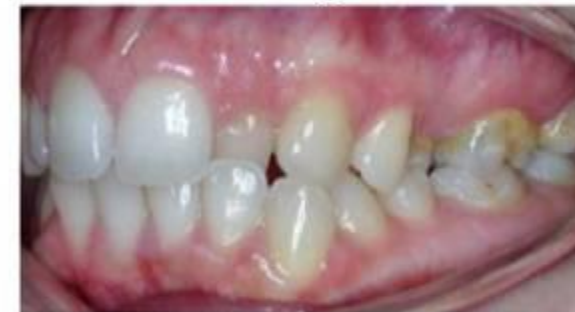

Cross bite of upper left  
lateral incisor

Mild crowding of lower arch

Patient did not want  
extractions

Courtesy of  
Dr. Asif Chatoo



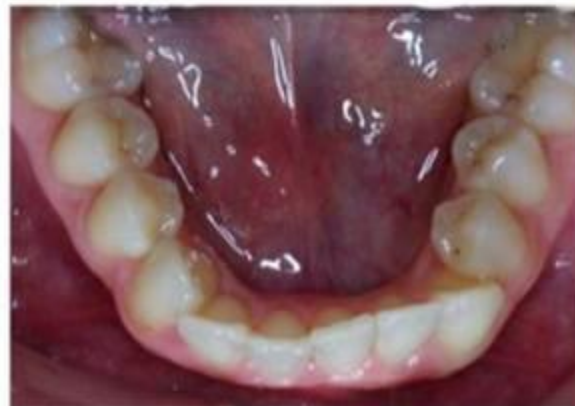

46 Weeks



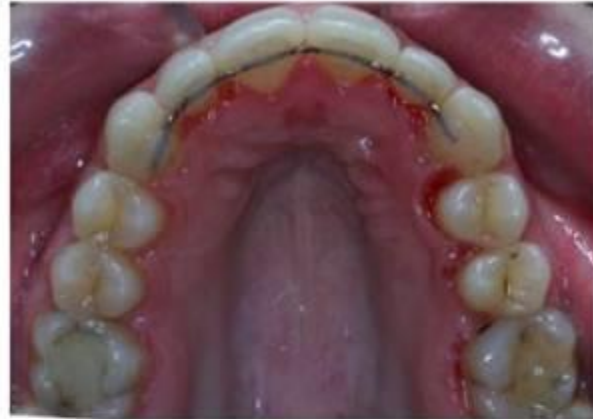

90% compliance with  
AcceleDent throughout  
treatment

Original treatment plan  
estimated at 78 wks



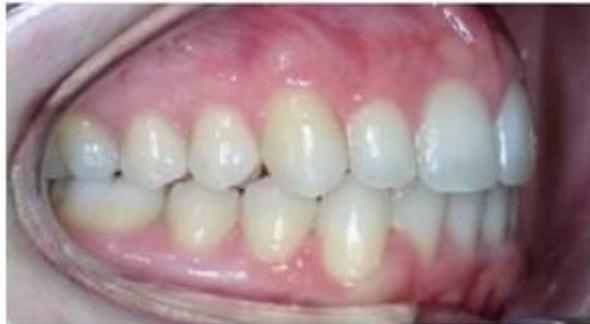

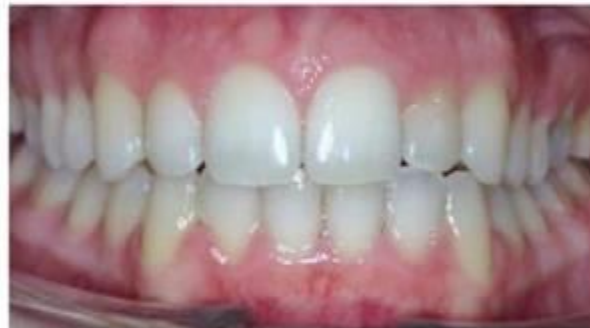

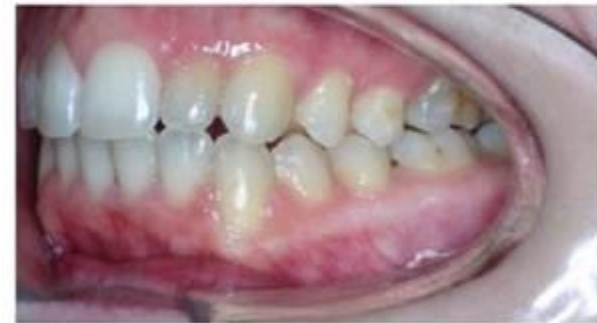

At patient request  
appliances removed 8  
wks early

Courtesy of  
Dr. Asif Chatoo

